Proceedings of the Pakistan Academy of Sciences: B Life and Environmental Sciences 61(1): 97-102 (2024) Copyright © Pakistan Academy of Sciences ISSN (Print): 2518-4261; ISSN (Online): 2518-427X http://doi.org/10.53560/PPASB(61-1)831



# Caffeine-Containing Local Products and Their Effects on Liver and Kidney Histopathology: A Comparative Study

# Anam Javed<sup>1</sup>\*, Rabia Manzoor<sup>2</sup>, Muhammad Adnan<sup>2</sup>, Ghulam Hayder<sup>2</sup>, Muhammad Aqil<sup>2</sup>, Gul e Saman<sup>2</sup>, and Gulshan Ashfaq<sup>2</sup>

<sup>1</sup>Biology Department, APSACS (Jinnah Campus), Gujranwala, Pakistan <sup>2</sup>School of Zoology, Minhaj University Lahore, Lahore, Pakistan

Abstract: Caffeine has several modified natural and synthetic forms and it is the most abundantly consumed drug around the globe. It is present in fruits, seeds and leaves of many plants but coffee contains highest content of caffeine and is considered its richest source. It is also found in much high ratio in non-alcoholic beverages, i.e., tea and carbonated drinks like coke. The aim of current mammalian model based investigation was to evaluate the possible histopathological variations influencing the function of kidney and liver due to the intake of selective caffeinated products: Arabica and Robusta beans' blend based coffee and coke. The 30 albino mice of male gender and 1.5 month age were acclimatized for ten days and later on, categorized as group I (control group which was treated with standard mice feed), experimental group II (treated with coffee blend) and experimental group III (treated with coke). The renal and hepatic histological sections were recorded at 40X. The ANOVA based statistical analyses showed that significant variations occurred in body weight, diameter of renal blood vessels, glomeruli and of necrotic areas of both experimental groups ( $p \le 5\%$ ). Moreover in hepatic tissues, vein wall thickness, diameter of bile ducts and liver lobules also indicated significant variations. The conclusion is excessive and regular intake of above mentioned composition having coffee and coke may result in diverse physiological disturbances and a programmed general public awareness is required regarding their limited intake.

Keywords: Caffeine, Coffee, Coke, Liver, Kidney.

# 1. INTRODUCTION

In daily life, exposure to caffeine products is quite common for people. Among these products, coffee (family Rubiaceae) has its 2 major species: Coffea arabica and Coffea robusta [1]. Though coffee is consumed round the globe but it also causes serious side effects on vital organs like in liver, disturbances in serum enzymatic activities, hepatic cirrhosis, hepatocellular carcinoma and other liver injuries and extent of damage varies from type of coffee and frequency of its consumption [2]. Similarly, excessive use of coffee causes nephrotoxicity, reduction of kidney volume and of glomerular diameter along with disturbances in blood serum urea and nitrogen levels and body weight loss [3]. Moreover, a soft drink usually consists of many ingredients, for example, a sweetener, carbonated water and either oragnic or synthetic additive.

Additionally, caffeine, food colours and stabilizers like constituents may be included in soft drinks. Similarly, a worldwide frequently consumed and much demanding soft drink is Coca-Cola (Coke). It metabollically boosts the ecstatic effect but its regular in take may results in metabolic disturbances espacially related to renal and hepatic finstions [4]. The effects of carbonated soft drinks on health are not clear; however, they are considered as a link with obesity, osteoporosis, renal and hepatic disorders along with other severe health problems which are linked and directly proportional to the usage of these drinks. Numerous compounds are present in carbonated soft drinks which consist of caffeine that is behaviorally active substance and has the highest consumption rate throughout the world [5].

In this regard, recent data suggests that

Received: January 2023; Revised: December 2023; Accepted: March 2024

<sup>\*</sup>Corresponding Author: Anam Javed <anam.javed09@yahoo.com>

excessive intake of coke may cause metabolic syndrome, hyperuremia, atherosclerosis, elevated level of uric acid and creatinine in blood and chronic kidney disease [6]. However, the average lethal dose of caffinated products is 200 mg/kg body weight and casue hepatic and renal toxicity [14, 15], like swelling of hepatocytes, renal vascular congestion, focal autotophy, epithelial degeneration [16]. In addition to this, liver toxicity was also reported but its comparative severity is not known yet in selected caffinated products [4]. That is why, coke and blended composition having coffee were selected in current research design to know the range of its possible renal and hepatic side effects spectrum.

## 2. MATERIALS AND METHODS

### 2.1. Sample Collection

The 30 albino mice (*Mus musculus*) of male gender and 1.5 months age (body weight around 28 g/ mouse) were bought from UVAS, Lahore.

### 2.2. Dose Preparation and Optimization

For dose preparation and optimization, 19.95 ml of water + 0.05 g of coffee (*C. arabica* and *C. robusta* blend) and its 0.1 ml was orally administrated as dose during experimentation, whereas 0.1 ml of coke was given without any dilution. Moreover, for control group 0.1 ml distilled water was given.

### 2.3. Study Design

Mice were acclimatized for 10 days in the animal house of Minhaj University Lahore at room temperature (25 °C  $\pm$  2 °C) and were fed locally available standard food and clean water. Then mice were grouped and tagged in control group labeled as (Control) while experimental group was distributed into experimental group A (treated with coffee: *C. arabica* and *C. robusta* blend) and experimental group B (treated with coke). The body weights of all mice were measured at the start and end of the experimentation [13].

### 2.4. Histopathological Observations

The renal and hepatic tissues of mice of both experimental groups were collected on weekly basis and for their fixation 10% formalin solution was used. Histological sections of liver and kidney were prepared and Haematoxyline and Eosin (H&E) staining was done. The microscopic readings were noted at 40X while microphotographs were captured at 10X with PixelPro software.

# **2.5 Statistics**

The data was statistically anlyzed through single factor analysis of variance using SPSS (Statistical Package for the Social Sciences) version 20 at  $p \le 5\%$  [7].

## 3. RESULTS AND DISCUSSION

The tabulated data is presenting the ANOVA based results of variations after intake of selective caffeinated products in mice body weight (Table 1). The mice body weight was significantly increased due to intake of coke than coffee (*C. arabica* and *C. robusta*) blend on completion  $2^{nd}$  week and a pattern of gradual body weight decline was noticed till 4<sup>th</sup> week, 15.33 g, 15 g and 14 g, respectively. Because presence of high sugar content in composition of coke results in body weight gain but in coffee the concentration of caffeine is high which boosts up body weight loss [8].

Whereas, variations based on vasodilation and vasoconstriction were noticed in histopathological studies of renal blood vessels diameter and wall thickness (Figure 1) and in this regard, significant rise was observed at the end of 2<sup>nd</sup> week in diameter



**Fig. 1.** Diameter of blood vessels of kidney, A = Control group, B = group A at the end of 1<sup>st</sup> week, C = group B at the end of 1<sup>st</sup> week, D = group A at the end of 4<sup>th</sup> week, E = group B at the end of 4<sup>th</sup> week presenting the diameter of vein ( $\mu$ m) with black arrows while blue arrows are indicating diameter of artery ( $\mu$ m). All microphotographs are taken at 100X magnification, H & E staining was used.

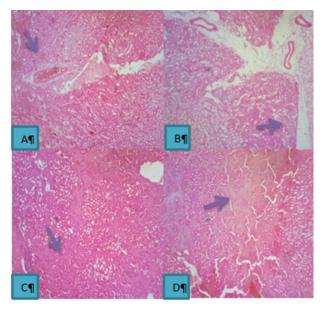

**Fig. 2.** Diameter of necrotic area of kidney, A = group A at the end of 1<sup>st</sup> week, B = group B at the end of 1<sup>st</sup> week, C = group A at the end of 4<sup>th</sup> week, D = group B at the end of 4<sup>th</sup> week presenting the diameter of necrotic area (µm) with purple arrows. All microphotographs are taken at 100X magnification, H & E staining was used.

of veins with 176.5  $\mu$ m (Table 2) after exposure to coke (group B) and it happened due to biochemical and genetic alterations [9]. However, impact of coffee (*C. arabica* and *C. robusta* blend) intake compared to coke was found more influential on glomerular diameter, and maximum increase was of 120.46  $\mu$ m on completion of 3<sup>rd</sup> week. Similarly, the diameter of kidney damaged area (Table 2) due to necrosis was significant (111  $\mu$ m) in histological sections of group A at 2<sup>nd</sup> week (Figure 2) which might be due to over stressed blood filtration in glomeruli because of vasodilatory influence leading to bursting effect of selected caffeinated products [10].

Table 1. Effect of caffeinated products on body weight (g).

Weeks	Mean $(\mu m) \pm S.EM(n)$						
	Control	Group A	Group B				
1	$1.33 \pm 0.33$ (3)	12 ± 1 (3)	12.67 ± 0.33 (3)				
2		8 ± 3 (3)	$*15.33 \pm 0.33$ (3)				
3		$6.67 \pm 0.882$ (3)	15 ± 1.155 (3)				
4		7 ± 1 (3)	*14 ± 2.082 (3)				
*Values of Mean $\pm$ SEM (n). Data of respective columns							

were compared by employing single factor analysis of

Moreover, the histopathological observations for blood vessels in liver tissues indicated variations but a prominent increase in arterial diameter of 198.7 µm in group A than group B (120.5 µm) at 3<sup>rd</sup> week stage (Table 4). But in case of veins the pattern of gradual vasoconstriction was noted in group A, while in group B at 3<sup>rd</sup> week stage (Figure 3) maximum diameter of 159.6 µm was recorded due to biochemical alterations at cell and molecular levels [9]. Table 5 is presenting significant results of diameter of bile duct till 28th day (83.47 µm) for group A compared to group B (70.8 µm) but overall considerable variations in bile duct diameter were observed in group B treated with coke. For the diameter of liver lobule significant results of 384.63 μm in group A and 151 μm in group B at 1<sup>st</sup> week, and 286.35 µm in group B (treated with coke) and 165.89 µm in group A (treated with selected coffee) at 4<sup>th</sup> week [11]. Another histopathological change was due to necrosis in hepatic tissue (Figure 4) which was noticed in both experimental groups but comparatively more tissue (164.84 µm) was damaged after intake of coke than coffee treated group of 142.65 µm [12] and and such effects of tissue hemorrage and necrosis have also been repoted in other recently examined caffiniated products [17].

Table 2. Effect of caffeinated products on renal artery and vein diameter (µm).

Weeks	Mean (µm) ± S.EM(n)						
	F	Renal Artery Diamete	er	Renal Vein Diameter			
	Control	Group A	Group B	Control	Group A	Group B	
1	$126.8 \pm 63.51$ (3)	110.95 ± 12.003 (3)	238.81 ± 26.48 (3)	117.29 ± 13.11 (3)	94.0433 ± 33.9 (3)	89.82 ± 17.4 (3)	
2		102.5 ± 20.16 (3)	$127.86 \pm 5.88 \ (3)$		90.87 ± 22.9 (3)	*176.5 ± 15.6 (3)	
3		97.213 ± 5.9 (3)	225.41 ± 62.31 (3)		$126.8 \pm 6.6$ (3)	$130 \pm 19.02$ (3)	
4		116.23 ± 5.6 (3)	$90.63 \pm 9.62 \ (3)$		164.84 ± 16.8 (3)	146.88 ± 6.93 (3)	

\*Values of Mean  $\pm$  SEM (n). Data of respective columns were compared by employing single factor analysis of variance and results were found significant at 5% (\*).

	Mean $(\mu m) \pm S.EM(n)$							
Weeks		Diameter of Glomer	Diameter of Renal Necrotic Area					
	Control	Group A	Group B	Group A	Group B			
1	57.06 ± 5 (3)	66.57 ± 3.7 (3)	61.3 ± 14.22 (3)	152.16 ± 6.6 (3)	150.05 ± 46.7 (3)			
2		$78.2 \pm 4.3$ (3)	$75.023 \pm 1.06 \ (3)$	* 111 ± 24.21 (3)	181.8 ± 5.6 (3)			
3		*120.46 ± 12.68 (3)	106.72 ± 6.43 (3)	$209.7 \pm 6.33 \ (3)$	$209.22 \pm 6.34 \ (3)$			
4		104.61 ± 3.17 (3)	103.6 ± 4.61 (3)	207.73 ± 8.8 (3)	$206.05 \pm 8 \ (3)$			

**Table 3.** Effects of caffeinated products on glomerular and renal necrotic area diameter ( $\mu$ m).

\*Values of Mean ± SEM (n). Data of respective columns were compared by employing single factor analysis of variance and significant results were found at 1% (\*).

**Table 4.** Effect of caffeinated products on diameter of liver artery and vein (µm).

	$Mean (\mu m) \pm S.EM(n)$							
Weeks Hepatic Artery Diameter			Hepatic Vein Diameter					
	Control	Group A	Group B	Control	Group A	Group B		
1	95.1 ± 11.43 (3)	155.33 ± 47 (3)	144.8 ± 26.54 (3)	110 ± 35.5 (3)	$262.0533 \pm 178.45 \ (3)$	108.834 ± 50.6 (3)		
2		134.2 ± 33.4 (3)	82.42 ± 5 (3)		223 ± 62 (3)	105.7 ± 11.032 (3)		
3		198.7 ± 72 (3)	120.5 ± 11.43 (3)		172.24 ± 9.4 (3 <b>)</b>	159.6 ± 34.84 (3)		
4		90.9 ± 16.61 (3)	137.7 ± 25.53 (3)		183 ± 34.4 (3)	108.84 ± 18.42 (3)		

\*Values of Mean  $\pm$  SEM (n). Data of respective columns were compared by employing single factor analysis of variance and no significant results were found.

Weeks _	Mean $(\mu m) \pm S.EM(n)$								
	Liver Bile Duct Diameter			Liver Lobule Diameter			Liver Necrotic Area		
	Control	Group A	Group B	Control	Group A	Group B	Group A	Group B	
1	63.4 ± 3.7 (3)	69.74 ± 5.5 (3)	$58.12 \pm 2.8$ (3)	$85.6 \pm 3.17$ (3)	*384.63 ± 77 (3)	$151.003 \pm 76.8$ (3)	117.3 ± 22.3 (3)	$108.84 \pm 8.3$ (3)	
2		65.51 ± 2.8 (3)	$62.34 \pm 2.8$ (3)		$150.05 \pm 28.5$ (3)	99.33 ± 19.05 (3)	$137.4 \pm 9.4$ (3)	$124.7 \pm 11.032$ (3)	
3		$74.5 \pm 20$ (3)	$73.44 \pm 8$ (3)		$153.22 \pm 13.77$ (3)	158.5 ± 41.6 (3)	$106.33 \pm 8.84$ (3)	105.7 ± 8.66 (3)	
4		*83.5 ± 2.8 (3)	70.8± 4.23 (3)	1	$166 \pm 23$ (3)	**286.4 ± 8.3 (3)	$142.65 \pm 13$ (3)	$164.84 \pm 40$ (3)	

Table 5. Effect of caffeinated products on bile duct, liver lobule and necrotic area diameter ( $\mu$ m).

\*Values of Mean ± SEM (n). Data of respective columns were compared by employing single factor analysis of variance and results were found at 5% (\*) and 1% (\*\*) significant for liver bile duct and lobule diameter. Whereas liver tissue necrosis based results were not found significant.

### 4. CONCLUSIONS

the present study, hepatic and renal In histopathological effects due to intake of selective caffeinated products were investigated and it can be concluded that the intake of C. arabica and C. robusta blend based coffee and coke imparted many physiological and histopathological variations in the body weight, diameter and thickness of blood vessels, glomeruli, bile duct, liver lobule and

necrotic area. Comparatively more side effects were observed in experimental group treated with selected composition having coffee than coke and the intake of this blend induces synergistic but damaging effects on liver and kidney of mice. The way, mammalian model of current study faced side effects; similarly, the regualr consumers of these local caffinated products may also suffer from hepatic and renal physiologocal disturbances which are usually overlooked yet due to lack of general

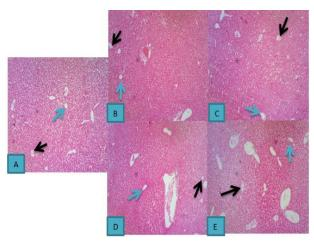

**Fig. 3.** Diameter of blood vessels of liver, A = Control group, B = group A at the end of 1<sup>st</sup> week, C = group B at the end of 1<sup>st</sup> week, D = group A at the end of 4<sup>th</sup> week, E = group B at the end of 4<sup>th</sup> week presenting the diameter of vein (µm) with black arrows while blue arrows are indicating diameter of artery (µm). All microphotographs are taken at 100X magnification, H & E staining was used.

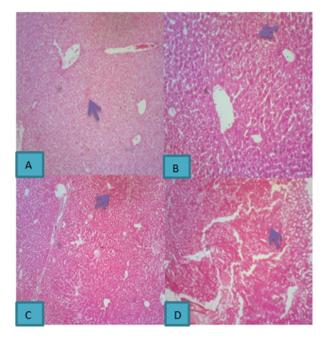

**Fig. 4.** Diameter of necrotic area of liver, A = group A at the end of 1st week, B = group B at the end of 1st week, C = group A at the end of 4th week, D = group B at the end of 4th week presenting the diameter of necrotic area (µm) with purple arrows. All microphotographs are taken at 100X magnification, H & E staining was used.

public awareness and such health related awareness should be provided to consumers through different research and elctronic media.

### 5. ACKNOWLEDGEMENTS

The authors are grateful the authorities of Minhaj

University, Lahore, Pakistan and University of Veterinary and Animal Sciences, Lahore, Pakistan for research assistance. Moreover, the current research work did not receive any financial assistance from funding agencies of the public and commercial sectors.

### 6. ETHICAL STATEMENT

The experimental protocols and procedures used in this study were approved by the Ethical Committee of the Directorate of Academics, Minhaj University Lahore, Pakistan with reference number: MUL/DA/11356.

#### 7. CONFLICT OF INTEREST

All authors have no conflict of interest.

### 8. REFERENCES

- 1. D. Mcdade, R.M. Patrick, and T.P. Labuza. In: Coffee: Emerging Health Effects and Disease Prevention, N.J. Hoboke, and Y.F. Chu (Eds.). *John Wiley & Sons, USA* (2012).
- 2. P. Muriel, and J. Arauz. Coffee and liver diseases. *Fitoterapia* 81(5): 297-305(2010).
- S. Bhattacharyya, R. Kumar, G. Sengupta, A.K. Hazra, and T.K. Sur. Chlorogenic acid enriched green coffee ameliorated renal injury in Rats. *Mymensingh Medical Journal* 29(4): 991-1000 (2020).
- O.B. Ilesanmi, and T.T. Odewale. Effect of classic soft drink Coca-Colaas a solvent in the administration of tramadol and diazepam on biochemical and histological changes in liver and kidney. Ukrainian Journal of Nephrology and Dialysis 3(67): 33-41(2020).
- A. El-Terras, M.M. Soliman, A. Alkhedaide, H.F. Attia, A. Alharthy, and A.E. Banaja. Carbonated soft drinks induce oxidative stress and alter the expression of certain genes in the brains of Wistar rats. *Molecular Medicine Reports* 13(4): 3147-3154 (2016).
- A.S. Bomback, V.K. Derebail, D.A. Shoham, C.A. Anderson, L.M. Steffen, W.D. Rosamond, and A.V. Kshirsagar. Sugar-sweetened soda consumption, hyperuricemia, and kidney disease. *Kidney International* 77(7): 609-616 (2010).
- A. Javed, and J.I. Qazi. Testosterone propionate promotes angiogenesis and nerve regeneration in extensor digitorrum longus muscle grafts. *Sindh University Research Journal-SURJ (Science Series)* 50(01): 59-64 (2018).
- B.H. Asl, H. Vaez, T. Imankhah, and S. Hamidi. Impact of caffeine on weight changes due to ketotifen administration. *Advanced Pharmaceutical Bulletin* 4(1): 83 (2014).
- 9. A. Alkhedaide, M.M. Soliman, A.E. Salah-Eldin, T.A. Ismail, Z.S. Alshehiri, and H.F. Attia. Chronic

effects of soft drink consumption on the health state of Wistar rats: A biochemical, genetic and histopathological study. *Molecular Medicine Reports* 13(6): 5109-5117 (2016).

- K. Zeghib, and D.A. Boutlelis. Food additive (sodium benzoate)-induced damage on renal function and glomerular cells in rats; modulating effect of aqueous extract of *Atriplex halimus* L. *Iranian Journal of Pharmaceutical Research* 20(1): 296-306 (2021).
- E. Dungubat, S. Watabe, A. Togashi-Kumagai, M. Watanabe, Y. Kobayashi, N. Harada, and Y. Takahashi. Effects of caffeine and chlorogenic acid on nonalcoholic steatohepatitis in mice induced by choline-deficient, L-amino acid-defined, high-fat diet. *Nutrients* 12(12): 3886 (2020).
- 12. M.G. Amer, N.F. Mazen, and A.M. Mohamed. Caffeine intake decreases oxidative stress and inflammatory biomarkers in experimental liver diseases induced by thioacetamide: biochemical and histological study. *International Journal of Immunopathology and Pharmacology* 30(1): 13-24 (2017).

- L.T. Ferreira, C.P.B. de Sousa Filho, M.P. Marinovic, A.C. Rodrigues, and R. Otton. Green tea polyphenols positively impact hepatic metabolism of adiponectin-knockout lean mice. *Journal of Functional Foods* 64: 103679 (2020).
- M.S. Al-Mozie, A.A. Khudhair, and M.B. Zubairi. Effect of caffeine therapeutic dose on rat organs: A biochemical and histological study. *International Journal for Sciences and Technology* 14(2): 15 (2019).
- 15. M.M. Anwar, and I.M.I. Laila. Mitigative effect of caffeine against diclofenac-induced hepato-renal damage and chromosomal aberrations in male albino rats. *BMC Complementary Medicine and Therapies* 22(1): 327 (2022).
- N.A. Salih, I.H. Abdul-Sadaand, and N.R. Abdulrahman. Histopathological effect of energy drinks (red bull) on brain, liver, kidney and heart in rabbits. *Medical Journal of Babylon* 15(1): 16-20 (2018).
- S.S. Bano, S. Ali, R. Rana, H. Ali, A. Ahmad, and T. Khurshid. Histological effects of caffeinated energy drink consumption and its withdrawal on kidneys of experimental rats. *Journal of Islamic International Medical College* 15(2): 128-132 (2020).